

Vascular lab report

Assessed by: Suleman Choudhury

Anterior view

Posterior view

Right GSV:

Prominent bulge in the proximal groin – 21mm

Proximal thigh – 5.7mm
Mid-thigh – 6.2mm

The GSV is not traceable in the distal thigh and calf.

The GSV lies straight and within the fascia in the proximal-mid thigh



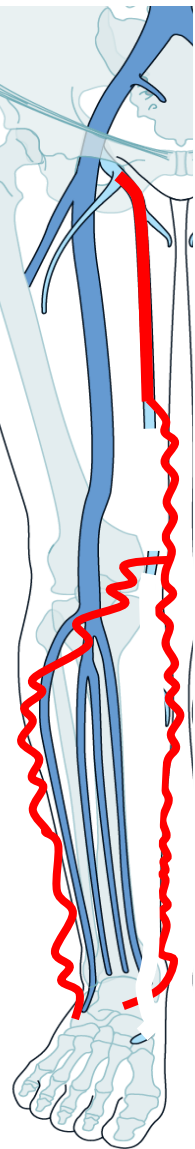

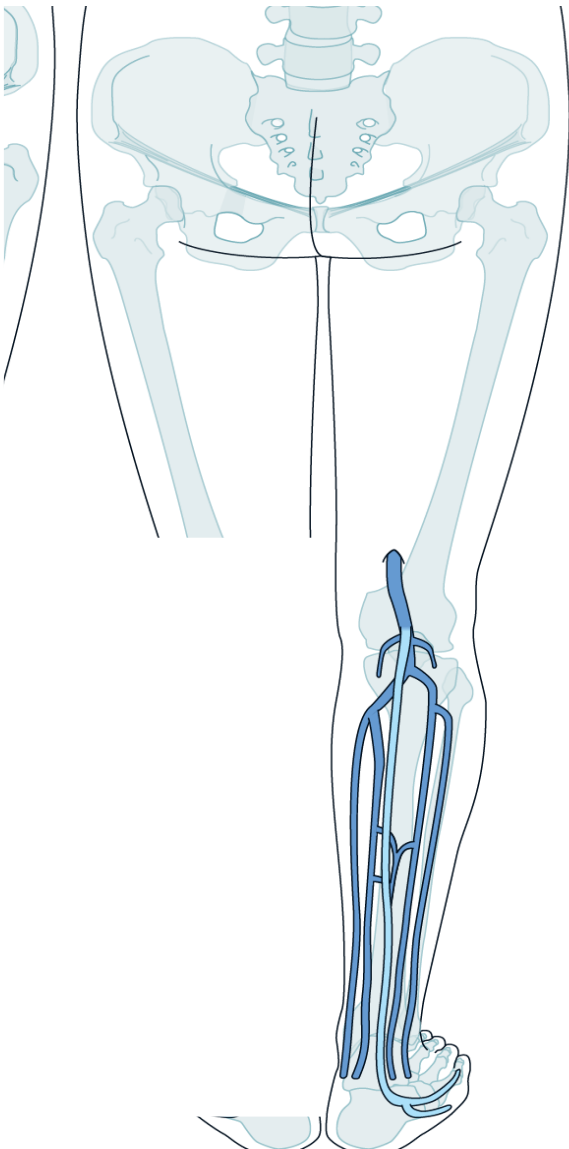

red colour denotes reflux



Competent superficial vein



Competent deep vein



Deep vein scarring

US Doppler lower limb veins Rt:

The Sapheno-Femoral Junction (SFJ) is patent and competent.

The Greater Saphenous vein (GSV) becomes incompetent from the level of the first valve site. The GSV fills varicose veins in the mid-thigh which course to the medial and lateral aspect of the calf. The GSV is not traceable from the distal thigh and in the calf.

The Sapheno-Popliteal Junction (SPJ) and Short Saphenous vein (SSV) are patent and competent.

All deep veins are all patent and competent.

No incompetent perforators detected.
